Case Report

A Rare Incidental Encounter of a Foreign Body in the Nasopharynx During Adenotonsillectomy: A Case Report from Tanzania

Zephania Saitabau Abraham ^{1*} Enica Richard Massawe ²Kassim Babu Mapondella ²Aveline Aloyce Kahinga ³ Siwillis Mithe ⁴ Daudi Ntunaguzi ²

¹Department of Surgery-University of Dodoma, College of Health and Allied Sciences, Dodoma-Tanzania Box 259, Dodoma-Tanzania, Email: <u>zsaitabau@yahoo.com</u>

²Department of Otorhinolaryngology-Muhimbili University of Health and Allied Sciences, Dar es Salaam, Tanzania Box 65001, Dar es Salaam-Tanzania

³Department of Otorhinolaryngology-Muhimbili National Hospital, Dar es Salaam, Tanzania Box 65000, Dar es Salaam-Tanzania ⁴Ministry of Health, Kenya

ABSTRACT

Foreign bodies may become lodged in various parts of the upper aerodigestive tract and establishing the presence of such foreign bodies is expected from health care practitioners. Foreign bodies may be classically organic or inorganic and their insertion into various parts of the aerodigestive tract may be deliberate or accidental. Majority of inhaled foreign bodies are reported in children and may even go unnoticed. There are scarce reported studies of foreign bodies in the nasopharynx. We are reporting an unusual case in which a foreign body in a child's nasopharynx went unnoticed for 9 months and was found incidentally during adenotonsillectomy.

INTRODUCTION

Although rare, foreign bodies when lodged in the nasopharynx, are otorhinolaryngological emergencies as they may descend into distal airways and cause upper airway obstruction (1-4). Aspirated foreign bodies are commonly reported in pediatric patients and account for emergencies (1).

Correspondence:

Dr. Zephania Saitabau Abraham University of Dodoma-College of Health and Allied Sciences Box 259, Dodoma-Tanzania Email: zsaitabau@yahoo.com Nasopharyngeal foreign bodies (NFBs) tend to produce minimal signs and symptoms and thus challenging to diagnose (1-3,5). A radiographic evaluation of the nasopharynx thus becomes imperative in all cases of untraceable foreign bodies (6-9). The lodgment sites of aspirated foreign bodies are diverse. Thus, a high index of suspicion is necessary and a meticulous examination of nasopharynx is of importance in every case of untraceable foreign body. Encountering aspirated foreign bodies having been lodged in the nasopharynx is a rare encounter and from the available literatures, this is the first documented case in Tanzania of a foreign body incidentally encountered during elective adenotonsillectomy.

Figure 1: Showing the foreign body (plastic material indicated by the arrow) after its removal from the nasopharynx

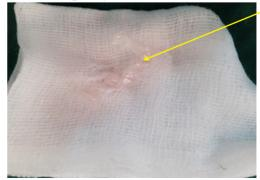

Figure 2: Showing palatine tonsils and adenoid tissue after their removal

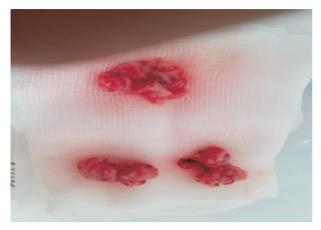

Case Presentation

A 5-year-old girl was admitted to undergo an elective adenotonsillectomy (Figure 2 showing palatine tonsils and adenoid tissue) at our hospital due to recurrent adenotonsillitis. She has been experiencing recurrent throat pain and snoring. Upon throat examination, she had grade 3 tonsils according to the Brodsky scale. However, x-ray of the nasopharynx-lateral view showed narrowing of the nasopharyngeal air column, which suggested adenoid hypertrophy. She underwent a routine preoperative assessment in which all laboratory test results were normal and anesthetist review approved the child to undergo the scheduled surgery. During adenotomy, two nasal catheters were introduced to ensure adequate exposure of the nasopharynx. Adenoid tissue was palpated and then curetted using adenoid curette. Further palpation to ensure complete removal of adenoid tissue ended up with a plastic material being removed from the nasopharynx (figure 1). Intraoperatively, nasal endoscopy was done and no any other foreign body was seen. Tonsillectomy was then done to accomplish the scheduled adenotonsillectomy. The child was kept in our ward and observed for 24 hours before discharging her home as per the set hospital protocols post-surgery.

Postoperatively, we asked the mother about the foreign body which was removed intraoperatively

and she reported a history of foul smelling right sided nasal discharge which upon anterior rhinoscopy and x-ray of the nasopharynx revealed no evidence of aspirated foreign body. The symptoms resolved after being given nasal decongestants.

DISCUSSION

Aspirated foreign bodies (AFBs) are somehow challenging to clinicians since they may present with non-specific signs and symptoms and in unwitnessed cases of AFBs, the diagnosis may be delayed or missed thus increasing morbidity and mortality to involved children (1,2,6-16). Despite the voluminous literature addressing pediatric foreign body aspiration, few studies have examined the clinical characteristics of cases involving delayed presentation (12,14). Available literatures, have reported the nasopharynx to be an uncommon site for foreign bodies and the reported cases include small objects such as a ring, tooth, leech and even a fish bone (2-5,13,17-19).

Shape and chemical nature of the FB also play a role in its migration. Irregularly shaped and sharp pointed objects are less likely to migrate since they easily stick to the mucosa. Inorganic FBs are usually inert and evoke less inflammatory response even if they migrate. Organic FBs can cause a severe inflammatory response and with fluid absorption, they can increase in size and may cause airway obstruction (1,20). Children younger than 36 months have a normal developmental curiosity and independence associated with reduced parental supervision. Altogether, these factors place them at an increased risk of foreign body aspirations; this age group has been shown to account for approximately 75% of reported cases (14,21).

The clinical presentation of aspirated nasopharyngeal foreign bodies may mimic other common pediatric conditions such as adenoid hypertrophy (4,5). The most common patient complaints include bilateral purulent rhinorrhea and nasal obstruction (2,4,5,17,22). Epistaxis, recurrent rhinosinusitis, halitosis, and otitis media with or without effusion may also occur in cases of prolonged nasopharyngeal lodgment (2-5,12,17).

A history suggestive of foreign body aspiration has been reported to be less likely in longstanding cases with its likelihood being 53% to 77% (14,23). Nasopharyngeal foreign body lodgment can occur in many scenarios, such as dislocation of a foreign body from the nasal cavity during extraction attempts, upward migration from the pharynx or esophagus after forceful pressure due to vomiting or coughing, traumatic penetration, or iatrogenic causes (5,17).

Generally, it's important to palpate thoroughly the n a s o p h a r y n x d u r i n g a d e n o t o m y o r adenotonsillectomy since a foreign body may lodge and contribute to snoring apart from adenoids which is commonly sought by Otorhinolaryngologists.

CONCLUSIONS

Foreign bodies isolated to the nasopharynx are uncommon but it should be considered as a potential diagnosis in patients presenting with persistent symptoms or new complaints with a positive history of foreign body aspiration. We describe the only reported case of a "plastic material" within the nasopharynx. The clinical presentation of foreign bodies in the nasopharynx can vary among individuals thus a strong index of suspicion, coupled with a thorough head and neck examination, will result in a proper diagnosis. Most nasopharyngeal foreign bodies may be safely removed transorally after oral endotracheal intubation.

Consent: Informed consent was obtained from the mother

Ethical approval: It was done in accordance with the Declaration of Helsinki

Conflicts of interests: We declare to have no competing interests

REFERENCES

- 1. Saitabau Z, Mrisho BE, Swai H, Ntunaguzi D, Massawe ER. An unusual long standing tracheal foreign body in a paediatric patient removed via tracheostome: A case report.
- 2. Gulati SP, Anshu WR. An impacted marble in the nasopharynx of an infant: a case report. Int J Otorhinolaryngol. 2009;9:2.

- 3. Mahmood S, Lello GE. Tooth in the nasopharynx. The British journal of oral & maxillofacial surgery. 2002 Oct;40(5):448.
- 4. Eghtedari F. Long lasting nasopharyngeal foreign body. Otolaryngology--Head and Neck Surgery. 2003 Sep;129(3):293-4.
- Alshehri WM, Al-Qahtani B. A Rare Incidental Finding of a Foreign Body in the Nasopharynx during Adenotonsillectomy. Case reports in otolaryngology. 2018;2018.
- 6. Salih AM, Alfaki M, Alam-Elhuda DM. Airway foreign bodies: A critical review for a common pediatric emergency. World journal of emergency medicine. 2016;7(1):5.
- Kumbhar S, Ashtekar SD, Kumbhar SK, Ashtekar RS. Tracheo-bronchial tree foreign body aspiration among children: A descriptive study. International J. of Healthcare and Biomedical Research. 2015 Apr;3(03):161-9.
- Dar NH, Patigaroo SA, Hussain T. Foreign body inhalation in children: clinical presentations and x-ray chest findings. International Journal of Medical Science and Public Health. 2016 Nov 1;5(11):2274-9.
- **9.** Merei J, Alsrehin M, Abu-Ekteish F. Foreign body aspiration in children: Current trends in the north of jordan. Jordan Medical Journal. 2008;42(1):28-33.
- Rothmann BF, Boeckman CR. Foreign bodies in the larynx and tracheobronchial tree in children: a review of 225 cases. Annals of Otology, Rhinology & Laryngology. 1980 Sep;89(5):434-6.
- 11. Chew HS, Tan HK. Airway foreign body in children. International Journal of Clinical Medicine. 2012 Dec 18;3(07):655.
- Aggarwal SK, Sinha SK, Ratan SK, Dhua A, Sethi GR. Complications of long-standing foreign body in the airway and their outcomes after endoscopic management: an experience of 20 cases. Journal of Laparoendoscopic & Advanced Surgical Techniques. 2015 Jan 1;25(1):81-7.
- 13. Ogut F, Bereketoglu M, Bilgen C, Totan S. A metal ring that had been lodged in a child's nasopharynx for 4 years. Ear, nose & throat journal. 2001 Aug;80(8):520-2.

- 14. Davies PH, Benger JR. Foreign bodies in the nose and ear: a review of techniques for removal in the emergency department. Emergency Medicine Journal. 2000 Mar 1;17(2):91-4.
- Sink JR, Kitsko DJ, Georg MW, Winger DG, Simons JP. Predictors of foreign body aspiration in children. Otolaryngology--Head and Neck Surgery. 2016 Sep;155(3):501-7.
- 16. Briggs RD, Pou AM, Friedman NR. An unusual catch in the nasopharynx. American journal of otolaryngology. 2001;22(5):354-7.
- 17. Singh RK, Varshney S, Bist SS, Gupta N. A rare nasopharyngeal foreign body. Online journal of Health and Allied sciences. 2008 Apr 10;7(1).
- Jagdish SK. Nasopharyngeal foreign body in a young child. Indian journal of otolaryngology and head and neck surgery: official publication of the Association of Otolaryngologists of India. 2011 Jul;63(3):285-6.

- 19. Kikuchi R, Isowa N, Tokuyasu H, Kawasaki Y. Intraoperative migration of a nail from the left B10b to the main bronchus. Interactive cardiovascular and thoracic surgery. 2007 Feb 1;6(1):92-3.
- 20. Blair D, Kim R, Mills N, Barber C, Neeff M. A heuristic approach to foreign bodies in the paediatric airway. International journal of pediatric otorhinolaryngology. 2014 Dec 1;78(12):2262-6.
- Bilgen C, Karci B, Uluöz Ü. A nasopharyngeal mass: leech in the nasopharynx. International journal of pediatric otorhinolaryngology. 2002 May 31;64(1):73-6.
- 22. Tokar B, Ozkan R, Ilhan H. Tracheobronchial foreign bodies in children: importance of accurate history and plain chest radiography in delayed presentation. Clinical radiology. 2004 Jul 1;59(7):609-15.